



## **Bartonella henselae Endocarditis in Laos – 'The Unsought Will Go Undetected'**

Sayaphet Rattanaovong, Pierre-Edouard Fournier, Vang Chu, Khamthavy Frichitthavong, Pany Kesone, Mayfong Mayxay, Mariana Mirabel, Paul N. Newton

### **► To cite this version:**

Sayaphet Rattanaovong, Pierre-Edouard Fournier, Vang Chu, Khamthavy Frichitthavong, Pany Kesone, et al.. Bartonella henselae Endocarditis in Laos – 'The Unsought Will Go Undetected'. PLoS Neglected Tropical Diseases, 2014, 8 (e3385), 10.1371/journal.pntd.0003385 . hal-01241660

**HAL Id: hal-01241660**

**<https://hal-amu.archives-ouvertes.fr/hal-01241660>**

Submitted on 10 Dec 2015

**HAL** is a multi-disciplinary open access archive for the deposit and dissemination of scientific research documents, whether they are published or not. The documents may come from teaching and research institutions in France or abroad, or from public or private research centers.

L'archive ouverte pluridisciplinaire **HAL**, est destinée au dépôt et à la diffusion de documents scientifiques de niveau recherche, publiés ou non, émanant des établissements d'enseignement et de recherche français ou étrangers, des laboratoires publics ou privés.

# *Bartonella henselae* Endocarditis in Laos – ‘The Unsought Will Go Undetected’



Sayaphet Rattanavong<sup>1</sup>, Pierre-Edouard Fournier<sup>2</sup>, Vang Chu<sup>3</sup>, Khamthavy Frichitthavong<sup>3</sup>, Pany Kesone<sup>3</sup>, Mayfong Mayxay<sup>1,4,5</sup>, Mariana Mirabel<sup>6,7,8</sup>, Paul N. Newton<sup>1,5\*</sup>

**1** Lao-Oxford-Mahosot Hospital-Wellcome Trust Research Unit, Microbiology Laboratory, Mahosot Hospital, Vientiane, Lao People's Democratic Republic, **2** URMITE, IHU Mediterranée-Infection, Faculté de Médecine, Aix-Marseille Université, Marseille, France, **3** Department of Cardiology, Mahosot Hospital, Vientiane, Lao People's Democratic Republic, **4** Faculty of Postgraduate Studies, University of Health Sciences, Vientiane, Lao People's Democratic Republic, **5** Centre for Tropical Medicine and Global Health, Churchill Hospital, University of Oxford, United Kingdom, **6** INSERM U970, Paris Cardiovascular Research Center - PARCC, Paris, France, **7** Université Paris Descartes, Sorbonne Paris Cité, Paris, France, **8** Assistance Publique-Hôpitaux de Paris, Hôpital Européen Georges Pompidou, Paris, France

## Abstract

**Background:** Both endocarditis and *Bartonella* infections are neglected public health problems, especially in rural Asia. *Bartonella* endocarditis has been described from wealthier countries in Asia, Japan, Korea, Thailand and India but there are no reports from poorer countries, such as the Lao PDR (Laos), probably because people have neglected to look.

**Methodology/Principal Findings:** We conducted a retrospective (2006–2012), and subsequent prospective study (2012–2013), at Mahosot Hospital, Vientiane, Laos, through liaison between the microbiology laboratory and the wards. Patients aged >1 year admitted with definite or possible endocarditis according to modified Duke criteria were included. In view of the strong suspicion of infective endocarditis, acute and convalescent sera from 30 patients with culture negative endocarditis were tested for antibodies to *Brucella melitensis*, *Mycoplasma pneumoniae*, *Bartonella quintana*, *B. henselae*, *Coxiella burnetii* and *Legionella pneumophila*. Western blot analysis using *Bartonella* species antigens enabled us to describe the first two Lao patients with known *Bartonella henselae* endocarditis.

**Conclusions/Significance:** We argue that it is likely that *Bartonella* endocarditis is neglected and more widespread than appreciated, as there are few laboratories in Asia able to make the diagnosis. Considering the high prevalence of rheumatic heart disease in Asia, there is remarkably little evidence on the bacterial etiology of endocarditis. Most evidence is derived from wealthy countries and investigation of the aetiology and optimal management of endocarditis in low income countries has been neglected. Interest in *Bartonella* as neglected pathogens is emerging, and improved methods for the rapid diagnosis of *Bartonella* endocarditis are needed, as it is likely that proven *Bartonella* endocarditis can be treated with simpler and less expensive regimens than “conventional” endocarditis and multicenter trials to optimize treatment are required. More understanding is needed on the risk factors for *Bartonella* endocarditis and the importance of vectors and vector control.

**Citation:** Rattanavong S, Fournier P-E, Chu V, Frichitthavong K, Kesone P, et al. (2014) *Bartonella henselae* Endocarditis in Laos – ‘The Unsought Will Go Undetected’. PLoS Negl Trop Dis 8(12): e3385. doi:10.1371/journal.pntd.0003385

**Editor:** Joseph M. Vinetz, University of California San Diego School of Medicine, United States of America

**Received:** July 27, 2014; **Accepted:** October 30, 2014; **Published:** December 11, 2014

**Copyright:** © 2014 Rattanavong et al. This is an open-access article distributed under the terms of the Creative Commons Attribution License, which permits unrestricted use, distribution, and reproduction in any medium, provided the original author and source are credited.

**Data Availability:** The authors confirm that all data underlying the findings are fully available without restriction. All relevant data are within the paper.

**Funding:** The work was funded by the Wellcome Trust (MMA, PNN). The funder had no role in study design, data collection and analysis, decision to publish, or preparation of the manuscript.

**Competing Interests:** The authors have declared that no competing interests exist.

\* Email: paul@tropmedres.ac

## Introduction

There has been emerging interest in the importance of *Bartonella henselae* endocarditis in the wealthier countries of Asia [1–3] but few data from poorer countries. We describe two patients admitted with this condition at Mahosot Hospital, Vientiane, Lao PDR (Laos), and discuss the public health implications.

## Methods

As part of a blood culture and infectious disease liaison service at Mahosot Hospital we identified thirty patients with culture

negative endocarditis 2006–2012 [4]. Mahosot Hospital (17.960 N, 102.612 E) is a primary-tertiary care teaching hospital of ~400 beds including cardiology and infectious disease wards. Patients were identified through liaison between the microbiology laboratory and the wards, especially with those performing cardiac ultrasound. Those aged >1 year admitted to Mahosot Hospital with definite or possible endocarditis according to modified Duke criteria were included in a retrospective study 2006–2012 and, since then, in a prospective study. The hospital has trans-thoracic echocardiography, with occasional trans-oesophageal echocardiography. Blood cultures were performed as described [5]. The clinical significance of positive blood cultures was determined by physicians at the time of the result. Acute and convalescent (when

## Author Summary

Infection of heart valves (endocarditis) with bacteria is an important condition, especially afflicting those with rheumatic heart disease, and has a high mortality if untreated. Most of the evidence for optimal antibiotic and surgical management comes from wealthy countries. There are no published data from poorer countries in SE Asia despite a high burden of rheumatic heart disease. We investigated the bacterial infections of heart valves in the Lao PDR (Laos) through heart ultrasound scans and analysis of patients' blood. We provide evidence of infection with the poorly understood bacteria *Bartonella henselae* (the cause of cat scratch disease) in two patients from Laos. We argue that it is likely that *Bartonella* endocarditis is more widespread than appreciated, as there are few laboratories in Asia able to make the diagnosis. This is important as it is likely that proven *Bartonella* endocarditis can be treated with simpler and less expensive regimens than "conventional" endocarditis. There have been great advances in the wealthy world in the diagnosis and treatment of endocarditis but these have not been assessed or implemented in poorer countries. More evidence on the causes and optimal management of endocarditis in low income countries is needed.

available) sera from those with culture negative endocarditis were tested for antibodies to *Brucella melitensis*, *Mycoplasma pneumoniae*, *Bartonella quintana*, *B. henselae*, *Coxiella burnetii* and *Legionella pneumophila* were tested for by indirect immunofluorescence assay (IFA) [6]. Sera exhibiting phase 1 immunoglobulin G (IgG) titers  $>1:800$  for *C. burnetii* or IgG titers  $>1:800$  for *Bartonella quintana* and *B. henselae* were considered as highly predictive of endocarditis caused by these microorganisms. We also considered total antibody titers  $\geq 1:256$  for *L. pneumophila* as positive. Specific antibodies to *Brucella melitensis* and *Mycoplasma pneumoniae* were detected with an immunoenzymatic antibody test and the Platelia *M. pneumoniae* IgM kit (Bio-Rad, Marnes-la-Coquette, France), respectively. Titers of  $>1:200$  were considered positive. When the results of the tests described above were negative, or when IgG titers to *Bartonella* were  $\leq 1:800$ , we performed Western blot using *B. henselae* and *B. quintana* antigens, followed by cross-adsorption as described [6]. Patients with *Bartonella* endocarditis exhibit specific Western blot profiles, different from other types of *Bartonella* infections [7].

## Ethics Statement

Patients gave informed written consent for a prospective description of the causes of infection approved by the Oxford Tropical Research Ethics Committee, UK, and the National Ethics Committee for Health Research, Laos.

## Results

Of the 30 patients tested, two were Western Blot positive for *B. henselae*. They had definite and possible endocarditis, respectively, by modified Duke criteria.

In 2012 a previously healthy 57-year-old army officer from Pakse, southern Laos, was admitted with one month of fever, headache, myalgia, back pain, productive cough and 4 days of chills and dyspnea. On examination he was afebrile, normotensive but with a pansystolic (3/6) murmur at the mitral and tricuspid areas with clear lungs and no peripheral signs of endocarditis. His admission peripheral blood count was white blood count (WBC)



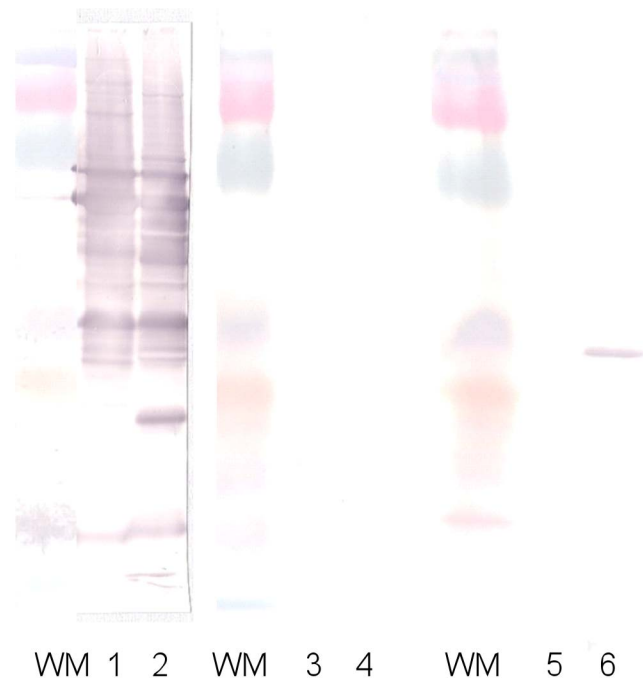

**Fig. 1. Western blot performed from the first patient's serum before and after cross-adsorption.** WM = Weight marker; lanes 1, 3 and 5: *B. quintana* antigen; lanes 2, 4 and 6: *B. henselae* antigen; lanes 1 and 2: unadsorbed serum; lanes 3 and 4: serum adsorbed with *B. henselae*; lanes 5 and 6: serum adsorbed with *B. quintana*. doi:10.1371/journal.pntd.0003385.g001

$7.2 \times 10^9/L$ , haemoglobin 7.4 g/dL, mean cell volume 79 fL, mean cell haemoglobin 24.6 pg and platelets  $159 \times 10^9/L$ . Transthoracic echocardiogram showed a vegetation on the mitral valve (maximum length 1.9 cm), with mild mitral regurgitation, mild aortic and tricuspid valve regurgitation. Three sets of blood cultures incubated for 7 days showed no growth. The patient exhibited IgG titers of 1:400 to both *B. henselae* and *B. quintana* in acute serum, and then 1:200 in the convalescent serum. He also had a specific Western blot profile for *B. henselae* endocarditis (Fig. 1). He was treated with intravenous ceftriaxone 2 g once a day for 6 weeks and gentamicin 240 mg/d for 2 weeks and was well at one year follow up.

A 69-year old housewife from Xaysettha district, Vientiane Capital, was admitted in 2008 with two months of fever, headache, arthralgia, back pain, myalgia, jaundice, diarrhea, productive cough and dyspnea, with a history of hypertension. She had been treated with ceftriaxone before admission. On examination she was afebrile and normotensive but with a systolic heart murmur. Her admission peripheral blood count showed hematocrit 32%, WBC  $4.5 \times 10^9/L$  (lymphocytes 62%) and platelets  $85 \times 10^9/L$ . Trans-thoracic echocardiogram demonstrated significant mitral and aortic valve disease but no vegetation: thickening of mitral valve ( $D \sim 5-6$  mm) with moderate to severe mitral regurgitation (regurgitant volume = 57 ml/s) and thickening of aortic valve with aortic regurgitation grade 1–2/4, and elevated estimated pulmonary artery systolic pressure of 70 mmHg. Five pairs of blood cultures, incubated for 7 days, showed no growth. The patient had negative IFA results to *Bartonella* species but her Western blot profile was typical of *B. henselae* endocarditis. She was treated with ceftriaxone 2 g/day for 14 days with resolution of symptoms but died of gastric perforation in 2011.

## Discussion

In Asia, *Bartonella* endocarditis has been described from Japan (*B. henselae* [1]), Korea (*B. quintana* [2]), Thailand (*B. henselae* [3]) and India (*B. quintana* [8]), but we found no reports from Cambodia, Lao PDR, Vietnam, Burma/Myanmar, China, Indonesia, Taiwan or Malaysia (PubMed using these country names and ‘*Bartonella*’ ‘endocarditis’). Two additional *Bartonella* species, resembling those reported as causing endocarditis elsewhere, have been described from Thailand, *B. vinsonii* from humans and *B. elizabethae* from rodents [9]. *B. henselae* occurs in cat fleas, and possibly ticks [10], and this pathogen has been recorded in fleas from Malaysia and Thailand but not elsewhere in mainland Asia [11,12].

It is likely that *Bartonella* endocarditis is more widespread than appreciated as few have looked and laboratories in Asia able to make the diagnosis are infrequent. The diagnosis of culture-negative endocarditis is most effectively performed from valve tissue, but there are few cardiac surgeons in rural Asia. Considering the high prevalence of rheumatic heart disease in Asia there is remarkably little evidence on the bacterial etiology of

endocarditis. Prospective investigations, especially at centers able to perform valvular surgery, would inform prevention and treatment policies for these very large populations devoid of evidence. Improved methods for the rapid diagnosis of *Bartonella* endocarditis are needed, as it is likely that proven *Bartonella* endocarditis can be treated with simpler and less expensive regimens (e.g. gentamicin for 2 weeks plus oral doxycycline for 6 weeks) than ‘conventional’ endocarditis [13], but multicenter trials to optimize treatment are also needed.

## Acknowledgments

We are very grateful to the directors and staff of Mahosot Hospital and to Rattanaphone Phetsouvanh and staff of the Microbiology Laboratory for all their assistance.

## Author Contributions

Conceived and designed the experiments: SR PEF VC KF PK MMa MMi PNN. Performed the experiments: PEF. Analyzed the data: SR PEF VC KF PK MMa MMi PNN. Wrote the paper: SR PEF VC KF PK MMa MMi PNN.

## References

1. Tsuneoka H, Yanagihara M, Otani S, Katayama Y, Fujinami H, et al. (2011) A first Japanese case of *Bartonella henselae*-induced endocarditis diagnosed by prolonged culture of a specimen from the excised valve. *Diagn Microbiol Infect Dis* 68: 174–6.
2. Lim MH, Chung DR, Kim WS, Park KS, Ki CS, et al. (2012) First case of *Bartonella quintana* endocarditis in Korea. *J Korean Med Sci* 27: 1433–5.
3. Watt G, Pachirat O, Baggett HC, Maloney SA, Lulitanond V, et al. (2014) Infective endocarditis in northeastern Thailand. *Emerg Infect Dis* 20: 473–6.
4. Mirabel M, Rattanavong S, Frichithavong K, Chu V, Kesone P, et al. (submitted) Infective endocarditis in the Lao P.D.R.: clinical characteristics and outcomes in a developing country.
5. Phetsouvanh R, Phongmany S, Soukaloun D, Rasachak B, Soukhaseum V, et al. (2006) Causes Of Community-Acquired Bacteremia And Patterns Of Antimicrobial Resistance In Vientiane, Laos. *Am J Trop Med Hyg* 75: 978–985.
6. Fournier PE, Thuny F, Richet H, Lepidi H, Casalta JP, et al. (2010) Comprehensive diagnostic strategy for blood culture-negative endocarditis: a prospective study of 819 new cases. *Clin Infect Dis* 51: 131–40.
7. Houpihan P, Raoult D (2003) Western immunoblotting for *Bartonella* endocarditis. *Clin Diagn Lab Immunol* 10: 95–102.
8. Balakrishnan N, Menon T, Fournier PE, Raoult D (2008) *Bartonella quintana* and *Coxiella burnetii* as causes of endocarditis, India. *Emerg Infect Dis* 14: 1168–9.
9. Bai Y, Kosoy MY, Diaz MH, Winchell J, Baggett H, et al. (2012) *Bartonella vinsonii* subsp. *arupensis* in humans, Thailand. *Emerg Infect Dis* 18: 989–91.
10. Cotté V, Bonnet S, Le Rhun D, Le Naour E, Chauvin A, et al. (2008) Transmission of *Bartonella henselae* by *Ixodes ricinus*. *Emerg Infect Dis* 14: 1074–80.
11. Mokhtar AS, Tay ST (2011) Molecular detection of *Rickettsia felis*, *Bartonella henselae*, and *B. clarridgeiae* in fleas from domestic dogs and cats in Malaysia. *Am J Trop Med Hyg* 85: 931–3.
12. Foongladda S, Inthawong D, Kositanont U, Gaywee J (2011) *Rickettsia*, *Ehrlichia*, *Anaplasma*, and *Bartonella* in ticks and fleas from dogs and cats in Bangkok. *Vector Borne Zoonotic Dis* 11: 1335–41.
13. Rolain JM, Brouqui P, Koehler JE, Maguina C, Dolan MJ, Raoult D (2004) Recommendations for treatment of human infections caused by *Bartonella* species. *Antimicrob Agents Chemother* 48: 1921–33.